Pathology Section

# Clinicopathological Evaluation of 223 Cases of Mature Cystic Teratoma, Ovary: 25-Year Experience in a Single Tertiary Care Centre in India

RUCHI RATHORE<sup>1</sup>, SONAL SHARMA<sup>2</sup>, DEEPSHIKHA ARORA<sup>3</sup>

## **ABSTRACT**

**Introduction:** Mature Cystic Teratoma (MCT) is the most common benign neoplasm of the ovary constituting 10-20% of all the ovarian tumours. Although, much has been published about ovarian teratomas, in English literature, there are very few retrospective cross sectional studies from India to understand the epidemiology of the disease.

**Aim:** To evaluate the prevalence, clinicopathological characteristics and complications of MCT of the ovary.

Materials and Methods: This was a retrospective study of 223 cases of MCT of ovary received over a period of 25 years from 1990 to 2014. The data regarding age, size, laterality, gross, morphological features, complications and surgery performed was retrieved from the archives of pathology department. Descriptive statistics was performed using SPSS software version 22 and the results were expressed as percentages.

**Results:** MCT constituted 20.2% of the total ovarian neoplasms and 78.5% of all the germ cell tumours. The mean age of the patients with MCT was 32.5±13.11 years and the mean size of tumour was 8.6±3.1 cm. Torsion was the most common complication of these tumours. Malignant transformation of this tumour though rare was seen in 3.5% of the cases.

Conclusion: MCT are most common tumours of the ovary. Though predominantly seen in reproductive age group, they may also be seen in children and postmenopausal women. Torsion is the most common complication of this tumour. Age of the patient and the size of the tumour are important prognostic factors in terms of malignant transformation of teratomas. Since 8.9% of these tumours were bilateral it is essential to thoroughly examine the contralateral ovary to rule out bilaterality. Early diagnosis and early treatment is essential to preserve fertility in these patients.

Keywords: Germ cell tumours, Malignant transformation, Ovarian neoplasms

## INTRODUCTION

The term 'Teratoma' is derived from a greek word "teraton" which means monster. It was named so because these tumours contain elements derived from all the 3 germ cell layers of the ovary. MCT are the most common germ cell tumours of the ovary accounting for 10-20% of all the ovarian tumours. They comprise approximately one third of all the benign ovarian neoplasms and are most common ovarian tumour in patients between 20 to 40 years of age [1]. Torsion, rupture and infection are more common complications of MCT [2,3] and only very rarely do these tumours undergo a malignant transformation. The possibility of such malignant transformation must be kept in mind when either the patient is over 45 years of age or the tumour diameter is more than 10 cm. [4]. Although there are several studies of MCT in Asian countries, there are only very few retrospective cross sectional studies from India to understand the epidemiology of the disease [5]. Since the prognosis for malignant transformation of MCT is very poor with a five year survival of only 15-30%, it is essential to diagnose and treat them early in the course of disease [6]. We retrospectively analysed the clinicopathological characteristics and the trends of all the teratomas of the ovary at our institution over a 25-year study period.

# **MATERIALS AND METHODS**

This was a retrospective study of all the teratomas of the ovary received in the Department of Pathology at a tertiary care hospital, India. It included a total of 242 cases of ovarian teratomas over a period of 25 years from 1990 to 2014. The data regarding age, size, laterality, gross, morphological features, complications and surgery performed was retrieved from the pathological archives and

analysed using SPSS software version 22. Descriptive statistics was used and the results were expressed as percentages.

## **RESULTS**

A total of 1102 ovarian neoplasms were received in our department during a period of 25 years from 1990 to 2014. 25.7% (284/1102) of all the ovarian tumours so received in our department were Germ cell tumours. Of the consecutive 242 cases of ovarian teratoma 223 were MCT. These were the most common tumours in our study forming 20.2% of the total ovarian neoplasms and 78.5% of all the germ cell tumours. [Table/Fig-1] represents the age wise distribution of various germ cell neoplasms found in our study. As is evident from the histogram, MCT was most common tumour in all the age groups. Apart from MCT there were 11 cases of immature teratoma and 8 cases of malignant teratoma each. The rate of malignant transformation of mature cystic teratoma was 3.5% in this study.

The mean age of the patients with MCT was  $32.5 \pm 13.11$  (mean  $\pm$  standard deviation) years ranging from 8 years to 70 years. The median age was 30 years. [Table/Fig-2] represents the age wise distribution of all the MCT included in our study. It was seen that maximum number of cases i.e., 39.4% were in the age group of 21–40 years and only 8% of patients presented beyond 50 years of age. It was noted that although the tumour incidence was common in reproductive age group, 25% of patients were also in the perimenopausal and postmenopausal age group.

[Table/Fig-3] represents the common clinical presentation of our patients. Lump abdomen was the most common presenting complaint in our study followed by pain abdomen. A 7.6% of the cases presented with acute pain abdomen due to torsion or rupture

of these tumours. While 10% of the patients were asymptomatic, 15.8% were diagnosed incidentally either during pregnancy work up, intraoperatively or during emergency cesarean section operations. Among those diagnosed during pregnancy 30% were diagnosed during the first trimester itself.

The complications of MCT were seen in total 32 cases which included torsion, rupture and malignant transformation [Table/Fig-4]. Torsion was the most common complication among all the other complications. It was seen that MCT was also the most common tumour to undergo torsion among the various ovarian tumours [Table/Fig-5]. Malignant transformation (MT) of this tumour though rare was seen in 3.5% (8/223) of the cases. Squamous Cell Carcinoma (SCC) was the most frequent MT seen in four out of eight cases (50%), followed by transitional cell carcinoma, adenocarcinoma and malignant melanoma. It was seen that 62.5% (5/8) of the patients developing MT were above 40 years of age. It was also noted that in 87.5% (7/8) of cases the size of the tumour developing this transformation was more than 10 cm. However, when the laterality was compared, equal number of patients developed, malignant transformation on left as well as right side.

# **Gross examination**

It was seen that while 50.3% of the tumours were right sided, 40.8% were left sided and the remaining 8.9% were bilateral in nature. The mean size of tumour was  $8.6\pm3.1$  cm ranging in size from 1.5 cm to 17 cm. The median size of MCT in our study was 8 cm. 73.9% of the tumours in our study were <10 cm in size.

Most of the tumours were either (56.9%) solid cystic or cystic on cut surface. There was no case of solid teratoma in our study. The variegated and haemorrhagic cut surface was seen in cases associated with torsion or rupture of these tumours. These solid cystic tumours were filled with a cheesy material in 89% cases but the presence of elements like teeth; bone and hair were also seen in some of them [Table/Fig-6].

# Microscopic examination

Histopathological examination revealed that all of the mature teratomas consisted of tissues derived from ectoderm and mesoderm. The endodermal derivatives were seen in 26% cases. Though, 6 cases of struma ovarii were also seen, these patients did not show any signs of hyperthyroidism [Table/Fig-7].

The ectodermal tissues consisted of skin with adnexa in almost all the cases, followed by keratin material, Nervous tissue and nerve fibers, transitional epithelium and least commonly choroid epithelium. Mesodermal derivatives included blood vessels, hematopoietic tissue, spindle shaped cells, adipose tissue, fibromuscular tissue, cartilage, skeletal muscle fibers, smooth muscle fibers, fibrocollagenous tissue, myxoid tissue and lymphatic. The endodermal derivative in the form of thyroid gland, respiratory epithelium and gastrointestinal tract Epithelium was seen in 84.7% cases (excluding glands). Endodermal derivatives appeared in the form of glands and ducts, thyroid tissue, respiratory and intestinal epithelium [Table/Fig-7]. Fifteen cases of epidermal cyst and 46 cases of benign simple cyst found were excluded from the final analysis.

#### **Treatment**

The treatment consisted of cystectomy in 48% of the cases, unilateral salpingoophrectomy in 30%, hysterectomy with bilateral salpingoophrectomy in 20% of cases. Remaining 2% of cases were treated with only bilateral salpingoophrectomy.

## **DISCUSSION**

Mature cystic teratomas (dermoid cysts) are one of the most common benign ovarian neoplasms, accounting for 10 to 20% of all ovarian tumours [7]. Teratomas may occur at any age but the

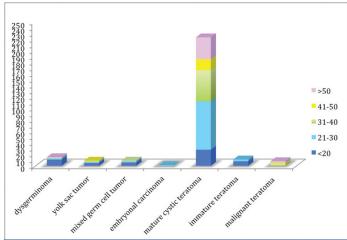

[Table/Fig-1]: Age wise distribution of various germ cell neoplasms in our study.

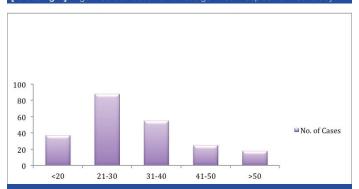

[Table/Fig-2]: Age wise distribution of all the mature cystic teratoma included in our study.

Presenting Complaint	Percentage of cases	
Pain	23.5	
Lump	33.7	
Cyst	7.3	
Asymptomatic	10.1	
Coincidental	15.8	
Polymennorrhea	4.4	
Infertility	4.8	

[Table/Fig-3]: Clinical presentation of patients

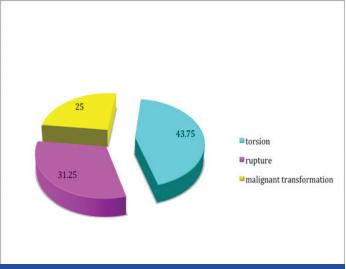

[Table/Fig-4]: Complications of mature cystic teratoma in our study.

peak incidence is reported between 20 and 40 years of age [1]. In this study we found that the 20% of all the ovarian tumours over the period of 25 years were mature teratoma. In accordance with the previous studies the average age of patients in our study was  $32.5 \pm 13.11$  with maximum cases in the reproductive age group

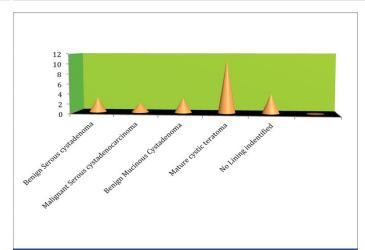

[Table/Fig-5]: Graphical representation of various tumours undergoing torsion in our study.

GROSS		
LATERALITY	No. Of Cases	Percentage of cases
Right	112	50.3
Left	91	40.8
Bilateral	20	8.9
SIZE (cm)		
<10	165	73.9
11 TO 20	57	27.5
21 TO 30	1	
CUT SECTION		
Cystic	66	29.6
Solid/Cystic	127	56.9
Variegated	12	5.3
Haemorrhagic	18	8.1
CONTENT		
Cheesy material	199	89.2
Bone and Teeth	10	4.4
Serous fluid	8	3.6
Mucinous fluid	6	2.7

[Table/Fig-6]: Gross examination findings of the patients.

(20-40 years). Since they are common in reproductive age group, it is essential to diagnose them early in life as conservative ovarian surgery done early has minimal impact on puberty and fertility [8]. It is hypothesized that they are found in this age group because of their development from a single primordial germ cell, which has completed meiosis I and where meiosis II is suppressed [9].

In our study 50.3% of teratomas were located on the right side, while 40.8% were on the left side and the remaining was bilateral. This was in contrast to Mumtaz et al., who found 64% cases on left side [10]. However, Ismail RS and Chun et al., found 72.2% and 55.4% of benign teratomas on right side respectively [11,12]. Bilateral teratomas are uncommon with the reported rate of 8.2 to 16.7% [13,14], which is consistent with our study.

The mean size of tumour was  $8.6 \pm 3.1$  cm, ranging in size from 1.5 cm to 17 cm with 73.9% of tumours being > 10cm in diameter. This is in accordance with the other studies where 60% of tumours were 5-10 cm in diameter [11,13,15,16].

Patients of teratoma develop symptoms like pain, menstrual irregularities, urinary and gastrointestinal complaints due to the size of these tumours [13,17]. The most common symptom of these

Types of ectodermal tissue	Cases
Squamous epithelium	204
Skin and appemndage	191
Keratin	156
Neural	5
Choroid epithelium	2
Transitional epithelium	6
Types of Mesodermal Tissue	Cases
Blood vessel	223
Bone	8
Cartilage	25
Fibroadipose tissue	215
Hematopoeitic tissue	17
Lymphatic	55
Myxoid	23
Skeletal muscle	47
Smooth muscle	189
Teeth	10
Types of endodermal tissue	Cases
Thyroid	6
Respiratory epithelium	87
Intestine	96
Glands	128

[Table/Fig-7]: Morphological types of tissue found in our study.

tumours was pain abdomen in the previous studies; however, in our series maximum number of patients (37%) presented with lump abdomen followed by pain abdomen in 25% of them. MCTs are known for being discovered as an incidental finding during a routine physical examination or during pelvic surgery for different reasons quite often, frequency of asymptomatic patients varies from 16.6 to 75.5% [17-22] in various studies. In our study, only 10% of patients were asymptomatic and 17% presented as a coincidental finding during antenatal period or caesarian section.

In our study, mature teratomas were complicated by torsion, rupture and malignant transformation. Torsion of the pedicle was the most common complication of these tumours with the frequency of 3.5 to 9.2% [13,14,18,19] in consistence with our study, where it was seen in 6.2% of the patients. However, in contrast to Kandasamy Vijayalakshmi et al., who reported mucinous cystadenoma to be the most common ovarian tumour undergoing torsion, our study reported MCT to be the same [23].

Malignant transformation of these tumours is a very rare complication occurring in 1 to 3% of patients, most often in the form of a squamous cell carcinoma [18,19,24]. Although, the most common malignancy to arise in our study was also squamous cell carcinoma, the incidence of malignant transformation was a bit higher than the reported literature accounting upto 3.5%. This relatively high incidence may be attributable to the fact that ours is a tertiary care center in a major metropolitan city and most of the patients with advanced diseases are referred to us from the various primary and secondary health care centers located in the two adjoining states including ours. Consistent with the previous studies, the most important prognostic factors for malignant transformation of mature teratomas appeared to be age and tumour diameter in this study [9,25]. Even thought, mature cystic teratomas occurred mostly in the reproductive age group, malignant transformation was more common in the post menopausal women [22].

Grossly, we found that all the tumours included in our study were either cystic or solid cystic which is consistent with the study conducted by Morillo et al., who found it in 96% cases [26]. But, unlike their study, we did not get any case of solid teratoma so far. The WHO

classification of ovarian tumours (2003) has separated epidermoid cysts from dermoid cysts [27]. This is because epidermoid cysts are considered to arise from squamous metaplasia of epithelial elements and are lined by stratified squamous epithelium, without evidence of mesodermal or endodermal tissue. However, only few cases of epidermoid cyst encountered during re-evaluation were not included in this study.

In our study, where skin and its appendages were the most frequent ectodermal derivatives, each constituting 95.6%, similar to other studies, it was observed in 100% of the tumours in a case series reported by Ayan et al., [21]. The mesodermal structures in the form of bone and/or cartilage either or both were detected in 8% and 15% of our cases [14]. In contrast, a much higher percentage of MCTs having bone and cartilage such as 22.9% bone and 18.7% cartilage reported by Ong HC et al., 19.1% bone and 39% cartilage in series of Sah et al., were reported by other studies [17,28].

## **LIMITATION**

Although, the duration of the study was long, it was conducted in only one tertiary care centre of India. Moreover, there are only few studies conducted on this topic from other parts of India. Hence, we recommend that more studies in the form of meta-analysis must be done to assess the exact burden of the disease.

## CONCLUSION

MCT are not only the most common germ cell tumours of the ovary but are also the most common tumours of the ovary itself. Though predominantly seen in reproductive age group they may also be seen in children and postmenopausal women. Mostly, the patients present with lump abdomen. Torsion is the most common complication of this tumour. Larger tumours are more prone to undergo torsion. Age of the patient and the size of the tumour are important factors in terms of malignant transformation of teratomas. Since 8.9% of these tumours were bilateral, it is essential to thoroughly examine the contralateral ovary to rule out this possibility. Early diagnosis and early treatment in terms of a conservative surgical approach may have a greater positive impact on the puberty and fertility of these patients.

## REFERENCES

- [1] Lakkis WG, Martin MC, Gelfand MM. Benign cystic teratoma of the ovary: a 6-year review. Can J Surg. 1985; 28(5):444-46.
- [2] Ngwalle KE, Hirawaka T, Tsuneyoshi M, Enjoji M. Osteosarcoma arising in a benign dermoid cyst of the ovary. Gynecol Oncol. 1990;37(1):143-47.
- [3] Aygun B, Kimpo M, Lee T, Valderrama E, Leonidas J, Karayalcin G. An adolescent with ovarian osteosarcoma arising in a cystic teratoma. J Pediatr Hematol Oncol. 2003;25(5):410-13.
- [4] Al-Rayyan ES, Dubqoum WJ, Sawalha MS, Nascimento MC, Pather S, Dalrymple CJ, et al. Secondary malignancies in ovarian dermoid cyst. Saudi Med J. 2009;30(4):524-28.
- [5] Nagamuthu EA, Mudavath P, Kishore N, Fatima SS, Samudrala S. Original research article on cystic ovarian lesions diagnosed as teratomas - a 2 year study in a tertiary care hospital. Int J Res Med Sci. 2016;4(9):4136-42.

- [6] Park JY, Kim DY, Kim JH, Kim YM, Kim YT, Nam JH. Malignant transformation of mature cystic teratoma of the ovary: experience at a single institution. Eur J Obstet Gynecol Reprod Biol. 2008;141(2):173-78.
- [7] Matz MH. Benign cystic teratomas of the ovary: a review. Obstet Gynecol Surv. 1961;16:591–94.
- [8] Azizkhan RG, Caty MG. Teratomas in childhood. Curr Opin Pediatr. 1996;8(3):287-92
- [9] Linder D, McCaw BK, Hecht F. Parthenogenic origin of benign ovarian teratomas. N Engl J Med. 1975;292(2):63-66.
- [10] Khan MM, Sharif N, Ahmad S. Morphological spectrum of mature ovarian teratoma. Gomal Journal of Medical Sciences. 2014;12(2).
- [11] Ismail RS. An evaluation of incidence of right-sided ovarian cystic teratoma visualized on sonograms. J Diagn Med Sonog. 2005;21:336-42.
- [12] Chun S, Jeon GH, Cho HJ, Ji YI. Comparison between incidence of right and left-sided ovarian cystic teratoma. J Reprod Endocrinol. 2012;4:43-48.
- [13] Comerci JT Jr, Licciardi F, Bergh PA, Grerori C, Breen JL. Mature cystic teratoma: a clinicopathologic evaluation of 517cases and review of the literature. Obstet Gynecol. 1994;84(1):22-28.
- [14] Ayhan A, Aksu T, Develioglu O, Tuncer ZS, Ayhan A. Complications and bilaterality of mature ovarian teratomas (clinicopathological evaluation of 286 cases). Aust N Z J Obstet Gynaecol. 1991;31(1):83-85.
- [15] Peterson WF, Prevost EC, Edmunds FT, Hundley JM Jr, Morris FK. Benign cystic teratomas of the ovary: a clinico-statistical study of 1,007 cases with a review of the literature. Am J Obstet Gynecol. 1955;70:368-82.
- [16] Caruso PA, Marsh MR, Minkowitz S, Karten G. An intense clinicopathologic study of 305 teratomas of the ovary. Cancer. 1971;27:343-48.
- [17] Ong HC, Chan WF. A clinico-pathological review of benign cystic teratoma of the ovary. Singapore M J. 1977;18(2):100-04.
- [18] Wu RT, Torng PL, Chang DY, Chen CK, Chen RJ, Lin MC, et al. Mature cystic teratoma of the ovary: a clinicopathologic study of 283 cases. Zhonghua Yi Xue Za Zhi (Taipei). 1996;58(4):269-74.
- [19] Hursitoglu BS, Demirtas GS, Demirtas O, Akman L, Yilmaz H. A clinico-pathological evaluation of 194 patients with ovarian teratoma: 7-year experience in a single centre. Ginekol Pol. 2013;84(2):108-11.
- [20] Papadias K, Kairi-Vassilatou E, Kontogiani-Katsaros K, Argeitis J, Kondis- Pafitis A, Greatsas G. Teratomas of the ovary: a clinico-pathological evaluation of 87 patients from one Institution during a 10-year period. Eur J Gynaecol Oncol. 2005;26(4):446-48.
- [21] Ayhan A, Bukulmez O, Genc C, Karamursel BS, Ayhan A. Mature cystic teratomas of the ovary: case series from one institution over 34 years. Eur J Obstet Gynecol Reprod Biol. 2000;88(2):153-57.
- [22] Pantoja E, Rodriguez-Ibanez I, Axtmayer RW, Noy MA, Pelegrina I. Complications of dermoid tumours of the ovary. Obstet Gynecol. 1975;45(1):89-94.
- [23] Vijayalakshmi K, Reddy GM, Subbiah VN, Sathiya S, Arjun B. Clinico-pathological profile of adnexal torsion cases: a retrospective analysis from a tertiary care teaching hospital. J Clin Diagn Res. 2014;8(6):OC04–OC07.
- [24] Bashyal R, Lee MC. Squamous cell carcinoma arising in ovarian mature cystic teratoma: report of three cases. Journal of Pathology of Nepal. 2012;2(3):248-
- [25] Canis M, Bassil S, Wattiez A, Pouly JL, Manhes H, Mage G, et al. Fertility following laparoscopic management of benign adnexal cysts. Hum. Reprod. 1992;7(4):529–31.
- [26] Morillo CM, Martín CF, Muñoz CV, González-Sicilia ME, González-Sicilia CE, Carrasco RS. Ovarian mature teratoma. Clinico-pathological study of 112 cases and review of the literature. Ginecol Obstet Mex. 2003;71:447-54.
- [27] Nogales F, Talerman A, Kubik-Huch RA, Tavassoli FA, Devouassoux-Shisheboran M. Germ Cell Tumours. In: Tavassoli FA, Devilee P, eds. World Health Organisation. Classification of Tumours. Pathology and Genetics Tumours of the Breast and Female Genital Organs. 4th ed. Lyon: IARC press, 2003. pp. 163-75.
- [28] Sah SP, Uprety D, Rani S. Germ cell tumours of the ovary: A clinicopathologic study of 121 cases from Nepal. J Obstet Gynaecol Res. 2004;30(4):303-08.

#### PARTICULARS OF CONTRIBUTORS:

- 1. Ex Senior Resident UCMS, Department of Pathology, Currently Assistant Professor, North Delhi Municipal Corporation Medical College, New Delhi, India.
- 2. Director and Professor, Department of Pathology, University College of Medical Sciences, Dilshad Garden, New Delhi, India.
- 3. Ex Junior Resident UCMS, Department of Pathology, Currently Medical Officer, CGHS, University College of Medical Sciences, Dilshad Garden, New Delhi, India.

# NAME, ADDRESS, E-MAIL ID OF THE CORRESPONDING AUTHOR:

Dr. Ruchi Rathore, J-90 Third Floor, Saket, New Delhi-110017, India. E-mail: ruchirathore13@gmail.com

FINANCIAL OR OTHER COMPETING INTERESTS: None.